# A Clinical Evaluation of Woulgan in the Management of Non Infected Diabetic Foot Ulcerations. Donna Welch, Advanced Podiatrist - Diabetes, Humber NHS Foundation Trust

#### Introduction:

Managing Diabetic Foot Ulcerations can be a challenge due to the various complications that can affect the healing process<sup>[1]</sup>. Unlike other chronic wounds, progression may be delayed by altered neutrophil function, diminished tissue perfusion and/or defective protein synthesis<sup>[2]</sup>. In addition plantar pressures during weight bearing activity in conjunction with peripheral neuropathy may lead to continued trauma. Prompt healing of any wound helps to reduce financial costs but more importantly minimises the physical and psychological effect to the individual patient. Clinicians have to consider the most appropriate dressing to optimise wound healing. Woulgan is a sterile gel consisting of water, glycerol, carboxymethylcellulose and Soluble Beta-Glucan (SBG). SBG is a yeast derived compound that acts on cells to accelerate healing.

#### Method:

Patients were selected to the evaluation meeting the following criteria:

- Wound measurements between 1–30cm squared
- Patient has a stalled wound for at least 4 weeks
- Wound exudate levels assessed as low to moderate
- Wound assessed as being free from classical signs of infection
- Patients HbA1c < 86mmol/mol</li>
- Patient was able to give informed consent and be monitored throughout the evaluation period

Patients consented to the use of Woulgan as a primary dressing. All secondary dressings were consistent with previous treatments, atrauman and secondary foam. Dressings were changed according to clinical need on average 2-3 times weekly. Appropriate sharp debridement and offloading was maintained throughout the evaluation period. Digital images were taken on a weekly basis. Data collected included: wound dimensions, wound bed presentation, exudate levels and pain analogue score. The ease of application and response to treatment was also documented.

- (1) Basu.S Shulka V. 2012. Complications of Wound Healing. Measurements in Wound Healing 109-144.
- (2) International Best Practice Guidelines: Wound Management in Diabetic Foot Ulcers. Wounds International, 2013. Available from: <a href="https://www.woundsinternational.com">www.woundsinternational.com</a>

**Disclosure**: The author received an honorarium from Biotec BetaGlucans

### Case study 1

Female patient aged 54 years had left leg bypass graft and amputation of left 3-4 toes following critical limb ischaemia. Newly diagnosed Diabetic with a HbA1c 64 mmol/mol. Patient presented with a left foot dorsal ulceration of 4 week duration. Ulcer measured 20mm x 25mm with adherent slough and necrosis to base and minimal granulation tissue to margins. Patient reported a pain scale of 3. Patient agreed to trial the Woulgan Gel. After 2 weeks of Woulgan application the dorsal wound had improved with reduced slough and necrosis. Pain scale was now recorded as 0 and the patient was very satisfied with the results. At week 2 the patient requested Woulgan be used on her amputation site also as current dressing was adhering and causing discomfort. The amputation site was assessed at this stage as being suitable for use of Woulgan Gel. The dressing increased patient comfort and caused minimal trauma to new tissue. Both ulcerations continued to improve with less slough visible in wound bed and healthy tissue forming. Both wounds decreased in size at each review and completely healed within 12 weeks.

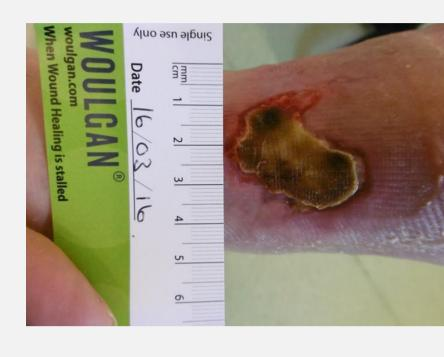

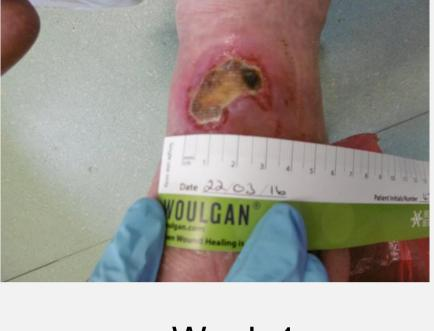

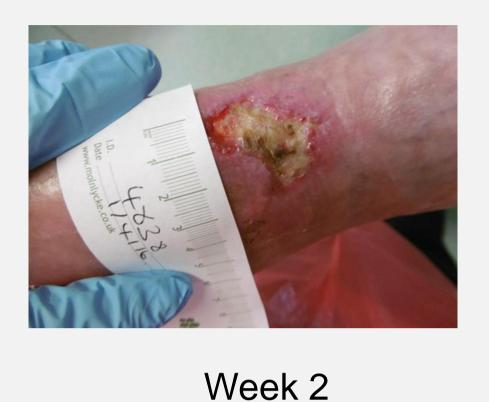

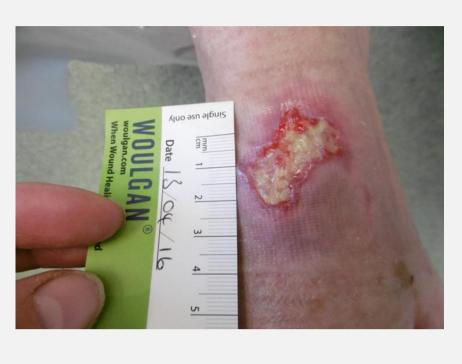

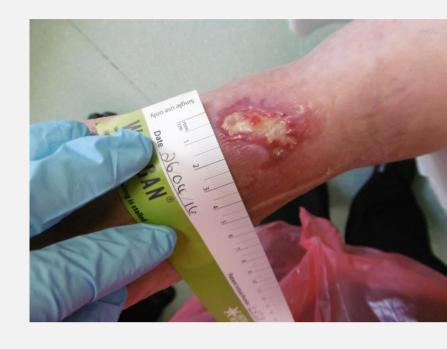

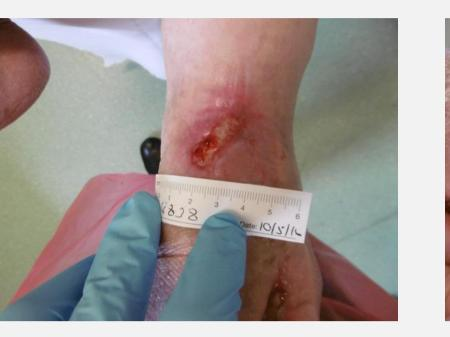

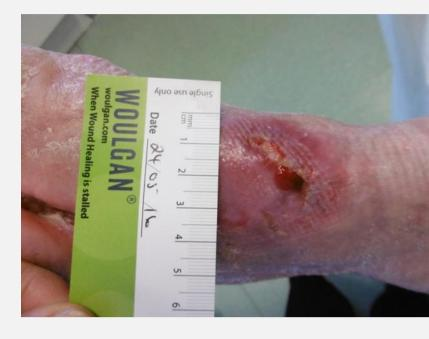

Assessment

ment Week 1

Adminder Ballet Land Ballet La

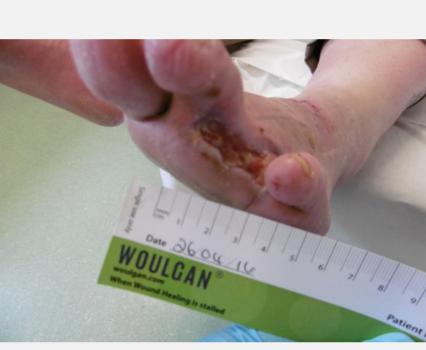

Week 4

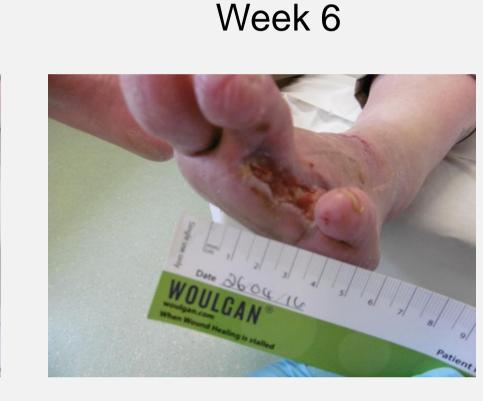

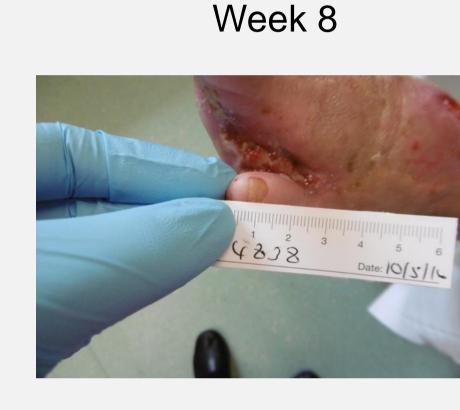

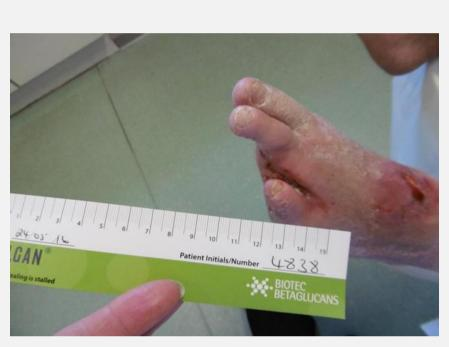

Week 10

# Case study 2

Male patient aged 49 years old. HbA1c 67mmol/mol. Right forefoot amputation 2010 which had never completely healed. Previous management has included various dressing types, bespoke footwear and filler. Patient required 1–2 weekly appointments within the Diabetic Foot Clinic and additional weekly wound clinic appointments with community nurses for dressings. Patient had suffered repeated episodes of infection requiring antibiotic treatment. Wound was assessed as appropriate for use of Woulgan Gel measuring 5mm x 10mm with low exudate levels, no pain and no signs of infection. Week 1 patient presented with minimal change to wound bed presentation but surrounding tissue and wound margins looking healthier. The ulcer continued to progress until completely healed at week 9. Patient remains intact 2 months after stopping the trial.



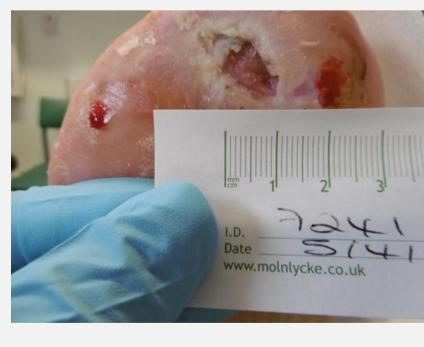

Week 1

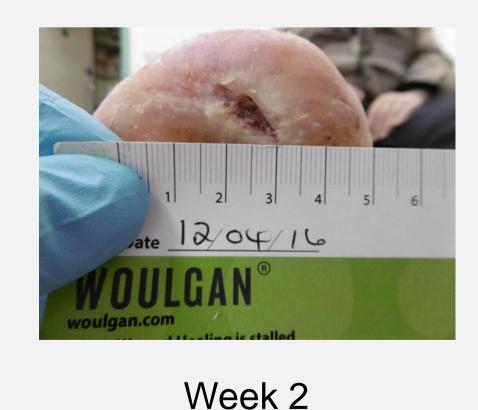

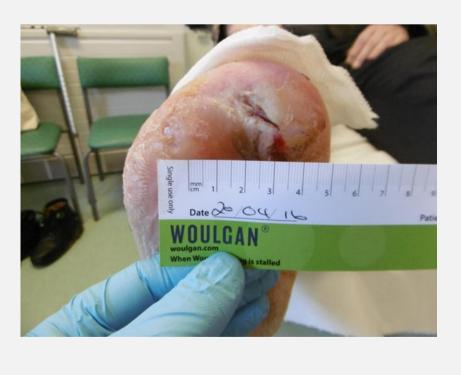

Week 3

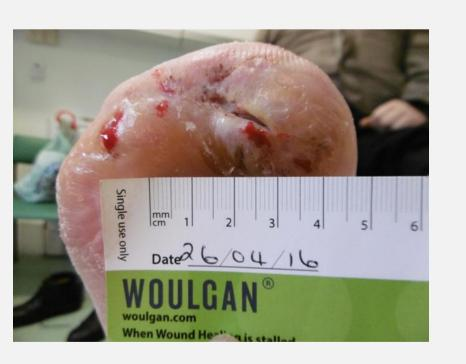

Week 4

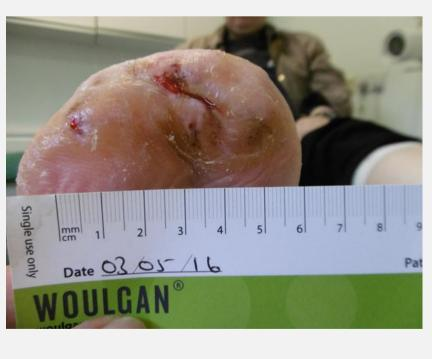

Week 5

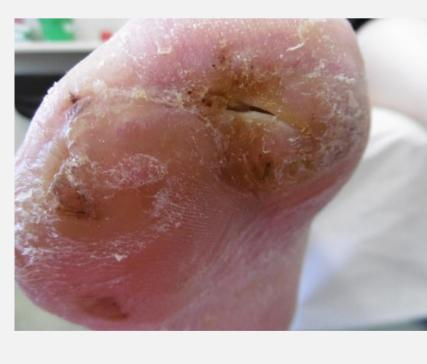

Week 7

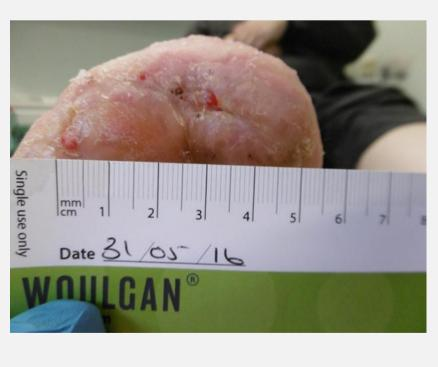

Week 9

Assessment

## Results:

In both patients the wounds healed and have remained intact since stopping the trial. Comfort on application and removal of dressing was reported as excellent and the pain levels were reduced in case study 1. The Woulgan was reported as very easy to apply.

#### **Conclusion:**

Woulgan was found to be an appropriate dressing in the management of non infected Diabetic Foot Ulcers with low to moderate exudate levels. It appeared to promote healing in wounds that were relatively static. The dressing produced very positive patient outcomes and feedback and was very easy to apply.